<u>Craniomandibular Osteopathy in Westies</u> and other Scottish Terrier Breeds

Craniomandibular osteopathy is a non-neoplastic disease that primarily affects the mandible and tympanic bullae in terriers, particularly Scottish, West Highland White and Cairn terriers. In one study, 66 of affected dogs were either West Highland White or Scottish Terriers. The disease also has been reported to occur in other breeds, including Irish Setters, English Bulldogs, Shetland Sheepdogs, Great Danes, Boxers, Labrador Retrievers, Doberman Pinschers, Pit Bull Terriers, Bullmastiffs and Akitas. It is important to recognize that the incidence of the disease is low; in one study, LaFond et al identified 35 cases of craniomandibular osteopathy in a study of more than 300,000 case records from 10 veterinary teaching hospitals, an incidence of 0.01%. Nineteen of the 35 cases occurred in Westies.

Craniomandibular osteopathy is known by several synonyms, such as 'mandibular periostitis', 'Westie jaw', 'Scottie jaw' and 'lion's jaw'. Thickening of the mandible and the bullae results in pain, particularly when the dog chews its food. In many cases, enlargement of the angular processes of the mandible and the bullae prevents the dog from fully opening its mouth. Typically, signs of pain first become evident when the dog is between 4 and 7 months of age, and may be associated with intermittent episodes of fever. The pain associated with the disease adversely affects the dog's ability to eat, gain weight and grow. In some cases, the disease may become self-limiting when the dog reaches 12 to 18 months of age. At this time, abnormal bone growth slows or even may cease, coinciding with completion of regular endochondral bone growth and ossification.

The severity of the disease, time of onset, and rate of progression vary considerably among affected dogs. A lack of a gender predisposition has been documented in two studies (Watson et al, 1995; LaFond et al, 2002). It also has been reported that the disease can affect several dogs in the same litter (Tronwald-Wigh et al, 2000). Although an early study of the genetics of

this disease, using retrospective pedigree analysis (Padgett et al, 1986), indicated that the disease is inherited as a simple autosomal recessive characteristic, this has recently been proven to be false. A more recent study at the University of Bern determined that a mutation in chromosome 5 causes the disease. In that study, approximately 85% of affected dogs had two copies of the mutation, 10% had one copy, and the remainder did not carry it. Thus, while the presence of the mutation strongly influences the presence of the disease, other genetic and/or environmental factors must be involved. The investigators also reported that incomplete penetrance can occur, meaning that dogs with one copy of the mutation might develop clinical signs, while others will not. The Westie Foundation coordinated the gathering of frozen samples for that research project, which were shipped to Switzerland. A genetic test now is available through OptiGen (www.optigen.com). The results of a study comparing three canine models of human rare bone diseases included craniomandibular osteopathy in Westies were published recently and are available online at the following site: http://journals.plos.org/plosgenetics/ article?id=10.1371/journal.pgen.1006037

Diagnosis of Craniomandibular Osteopathy

The signs of craniomandibular osteopathy first identified by owners of affected dogs are difficulty grasping, holding and chewing food, drooling, and swelling of the face around the jaw. Some affected dogs may appear to be painful when the mouth is opened, and it may not be possible to open the dog's mouth fully. It has been reported that a painful reaction may be elicited when the dog's jaw and the joint between the jaw and skull (temporomandibular joint) are palpated (Padgett et al, 1986). Some affected dogs may be febrile, and some appear swollen over the jaw, temporomandibular joint, and at the base of the skull. This swelling is due to excessive growth of disorganized bone. Common laboratory tests typically are not useful in diagnosing this disease, and inconsistent results are obtained when indicators of bone remodeling or proliferation (e.g., serum inorganic phosphorus or alkaline phosphatase) are evaluated.

Common Clinical Findings
4 – 7 Months of Age
Mandible and Tympanic Bullae
Pain When Eating

Affected dogs have difficulty grasping, holding and chewing food, drooling, and swelling of the face around the jaw.

A definitive diagnosis of craniomandibular osteopathy is usually made by identifying the characteristic changes seen on radiographs (x-ray images) of the temporal bone of the skull and the mandible of affected dogs (Schwarz et al, 2002). These changes include a disorderly proliferation of bone on the surfaces of the affected bones (mandible and temporal bone) that limits the function of the temporomandibular joint between these bones (*Figures 1-3*). In most affected dogs, the changes occur bilaterally and in about one-third of dogs the changes are limited to the mandible. It is important to know that this proliferation of bone is not a tumor (neoplasm).

The rate at which proliferation of bone occurs differs among dogs. In some dogs, the degree of proliferation is minimal and this results in minimal loss of function. In other dogs, however, the proliferating bone restricts movement of the temporomandibular joint, the dog's ability to open its mouth, grasp and chew food is reduced. In very severe cases, affected dogs can only open their mouth to a limited degree

and experience very significant pain when trying to grasp food and chew. These severely affected dogs cease using the muscles that control these functions, and the muscles atrophy (shrink in size). This loss of muscle in the head and jaw may further compromise the dog's ability to eat. In the most severe cases, the proliferating bone may fuse the bones of the jaw to those of the skull. These severely affected dogs rarely show improvement clinically.

The changes that occur in this disease include bony proliferation, bone remodeling, increased connective tissue within and surrounding bone, and variable degrees of inflammation in and around bone (Riser et al, 1967). It is possible that the inflammation may play a role in the development of the condition, perhaps by supplying specific growth factors that stimulate bone growth. Consequently, affected dogs are often administered antiinflammatory drugs in an effort to control pain, reduce the fever, and perhaps slow progression of disease.

Craniomandibular osteopathy Normal mandible Craniomandibular osteopathy

Figure 1 - An illustration depicting the abnormal thickening of the bones in a dog with craniomandibular osteopathy.

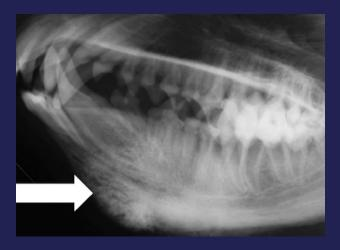

Figure 2 - Lateral radiographic view of the disorderly bony proliferation (white arrow) on the mandible (lower jaw) of a dog with CMO. The top of the skull is at the top of the figure, and the teeth/tooth roots clearly visible for reference. (Figure courtesy of Dr. Greg Daniel, VMRCVM; all rights reserved)

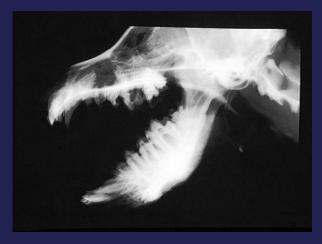

Figure 3 - Radiograph of anesthetized dog with CMO, with mouth open and view taken from the nose toward the back of the mouth. An endotracheal tube can be seen in the mouth (center, lower). Bilateral (both sides) disorderly bone growth on the mandibles and temporomandibular joints (white arrows) can be seen. The growth of this bone limits opening and closing of the mouth, ability to eat, is associated with pain and can be irreversible. (Figure courtesy of Dr. Martha Moon Larson, VMRCVM; all rights reserved)

In rare cases, dogs may have radiographic evidence of bone proliferation on the mandible and skull, but not have trouble eating. Equally uncommon, some dogs may have disorderly proliferation of bone on other bones in the body, including the bones of the legs (Padgett et al, 1986).

Other Things to Consider

Although Westies as a breed are more likely to develop craniomandibular osteopathy, the condition is relatively rare and there are several other reasons why a Westie might be having difficulty eating or a painful mouth. A good saying to remember is "Common things happen commonly", and the following possible causes for these clinical signs should be considered first (listed in no particular order):

- Abnormalities of the teeth and gums
- Mouth, nose and throat infections
- Oral ulcers or ulcers elsewhere in the digestive tract
- Strains, sprains and fractures
- Tumors of soft tissues and bones of the skull and jaw
- Inflammation of the muscles of the head and neck
- Palatability of food items offered
- Exposure to toxins in the diet or environment

It is very important to see your veterinarian if your Westie is failing to gain weight, has trouble eating, appears to be painful or is drooling.

Treatment of Craniomandibular Osteopathy

There is some controversy regarding the progression of craniomandibular osteopathy. Most veterinarians indicate that the disease is selflimiting, often regresses (slows and stops with age) and at times completely resolves (Riser et al, 1967; Alexander, 1983), although there is variability in the progression of the disease. In their review, Watson and colleagues (1995) noted that bony proliferations may show smoothing and remodeling in some bones of some dogs.

Many veterinarians advocate the use of antiinflammatory drugs to help control pain, fever and swelling in dogs with the disease. The judicious use of these drugs (both corticosteroids and nonsteroidal drugs, such as aspirin, carprofen and meloxicam) allows affected dogs to eat and drink. While attempts have been made to surgically eliminate the bony fusions in the temporomandibular joint of severely affected dogs, this approach has not been successful. It is clear that the best approach is to prevent the development of the condition by selective breeding.

Current Research About Craniomandibular Osteopathy

Due to its rare nature, there has not been a lot of research on craniomandibular osteopathy in dogs in recent years. There are, however, some recent reports that we believe deserve being reviewed and some information about a non-neoplastic proliferative bone disease in humans that might be of interest.

In 2002, LaFond and colleagues performed a large-scale epidemiological study designed to identify breeds of dogs at risk for 12 different developmental orthopedic diseases, including craniomandibular osteopathy. This study involved examination of data from medical records of dogs presented to 10 veterinary teaching hospitals. The frequency of different developmental orthopedic diseases ranged from a high of more than 10,000 cases of hip dysplasia to the low of 35 cases of craniomandibular osteopathy, more than half of which were in Westies. This study underscored the fact that the disease occurs in Westies, but that its incidence is low.

LaFond, E, Breur, GJ, Austin, CC, "Breed susceptibility for developmental orthopedic diseases in dogs," Journal American Animal Hosp Assoc 38:467-477, 2002.

In this recent clinical case study, an 8-month old Airedale Terrier was examined because she was head shy, was painful when the left side of her face and head were palpated, and her appetite had decreased. MRI was used to assess the bony and soft tissues structures of her head. The abnormalities identified involved the mandibles, frontal bones and calvarium, and included both bony proliferation and resorption that are characteristic of craniomandibular osteopathy. Based on these findings, a bone marrow biopsy sample was obtained and examined microscopically. The findings of that examination also were consistent with a diagnosis of craniomandibular osteopathy. Treatment included administration of non-steroidal anti-inflammatory drugs. The clinical signs of pain, shyness, and swelling had resolved when the dog was re-evaluated 3 months later.

Matiasovic M, Caine A, Scarpante E, Cherubini GB. Imaging diagnosis: Magnetic resonance imaging features of craniomandibular osteopathy in an Airedale Terrier. Vet Radiol Ultrasound. 2015 Oct 15. doi: 10.1111/vru.12304. [Epub ahead of print] PubMed PMID: 26466748.

This 4-month old Westie was presented for examination and treatment of a deformity involving both forelegs. The bones were thickened, as were the dog's mandible and skull. The dog also appeared to be painful when the mandibles were palpated. Radiographic findings were consistent with craniomandibular osteopathy and microscopic examination of samples of the affected bones in the legs revealed findings also consistent with this disease. The deformities were corrected surgically and the dog's behavior and appetite resolved over time.

Pettitt R, Fox R, Comerford EJ, Newitt A. Bilateral angular carpal deformity in a dog with craniomandibular osteopathy. Vet Comp Orthop Traumatol. 2012; 25(2):149-54.

Some aspects of the development of craniomandibular osteopathy in Westies are consistent with a disease in people called Paget disease of bone. In that condition, there is evidence of excessive bone resorption and new bone formation. Like craniomandibular osteopathy, this disease affects the skull, but it rarely affects the mandibles. It often affects the spine, causing clinical symptoms related to nerve compression. Unlike craniomandibular osteopathy, however, Paget disease of bone is caused by a mutation in a single gene and is an autosomal dominant disease. Therefore, only one parent must have the mutation in order for the disease to appear in offspring.

Acknowledgements

Mr. Matthew Crotts, a medical illustrator in Educational Resources, created the illustrations used in this chapter, and Dr. Scott Secrest in the Department of Veterinary Biosciences & Diagnostic Imaging provided the radiographs. Both Mr. Crotts and Dr. Secrest are in the College of Veterinary Medicine at the University of Georgia.

Relevant References

Alexander, JW, "Selected skeletal dysplasia: Craniomandibular osteopathy, multiple cartilaginous exostosis, and hypertrophic osteodystrophy," Vet Clin North America: Small Animal 13:5570, 1983

Franch, J, Cesari, JR, Font, J, "Craniomandibular osteopathy in two Pyrenean mountain dogs," Vet Rec 142: 455459, 1998

Huchkowsky SL. Craniomandibular osteopathy in a bullmastiff. Can Vet J. 2002. Nov; 43(11):883-5.

Hytönen MK, Arumilli M, Anu K. Lappalainen AK, Owczarek-Lipska M, Jagannathan V, Hundi S et al. Molecular Characterization of Three Canine Models of Human Rare Bone Diseases: Caffey, van den Ende-Gupta, and Raine Syndromes. PLOS Genetics. 2016, http://dx.doi.org/10.1371/journal.pgen.1006037

LaFond, E, Breur, GJ, Austin, CC, "Breed susceptibility for developmental orthopedic diseases in dogs," Journal American Animal Hosp Assoc 38:467-477, 2002

Matiasovic M, Caine A, Scarpante E, Cherubini GB. Imaging diagnosis: Magnetic resonance imaging features of craniomandibular osteopathyin an Airedale Terrier. Vet Radiol Ultrasound. 2015 Oct 15. doi: 10.1111/vru.12304. [Epub ahead of print] PubMed PMID: 26466748.

McConnell JF, Hayes A, Platt SR, Smith KC. Calvarial hyperostosis syndrome in two bullmastiffs. Vet Radiol Ultrasound. 2006 Jan-Feb;47(1):72-7.

Padgett, FA, Mostosky, UV, "Animal model: The mode of inheritance of craniomandibular osteopathy in West Highland White Terriers," Amer J Med Genetics 25: 913, 1986

Pastor, KF, Boulay, JP, Schelling, SH, Carpenter, JL, "Idiopathic hyperostosis of the calvaria in five young Bull Mastiffs," Journ Amer Anim Hosp Assn 36:439-445, 2000.

Pettitt R, Fox R, Comerford EJ, Newitt A. Bilateral angular carpal deformity in a dog with craniomandibular osteopathy. Vet Comp Orthop Traumatol. 2012; 25(2):149-54.

Ratterree WO, Glassman MM, Driskell EA, Havig ME. Craniomandibular osteopathy with a unique neurological manifestation in a young Akita. J Am Anim Hosp Assoc. 2011 Jan-Feb;47(1):e7-12.

Riser WH, Parkes LJ, Shirer JF. Canine craniomandibular osteopathy. J Am Vet Radiol Soc 8:23, 1967.

Schwarz, T, Weller, R, Dickie, AM, Konar, M, Sullivan, M, "Imaging of the canine and feline temporomandibular joint: A review," Vet Radiol Ultrasound 43: 85-97, 2002

Shorenstein B, Schwartz P, Kross PH. What is your diagnosis? Craniomandibular osteopathy. J Am Vet Med Assoc. 2014 Sep 1;245(5):491-2.

Taylor, SM, Remedios, A, Myers, S, "Craniomandibular osteopathy in a Shetland Sheepdog," Can Vet Journ 36: 437-439, 1995.

Thompson DJ, Rogers W, Owen MC, Thompson KG. Idiopathic canine juvenile cranial hyperostosis in a Pit Bull Terrier. N Z Vet J. 2011 Jul;59(4):201-5.

TronwaldWigh, G, Ekman, S, Hansson, K, Hedhammar, A, Hard, C, Segerstad, AF, "Clinical, radiographical, and pathological features in 12 Irish Setters with canine leukocyte adhesion deficiency," J Small Animal Practice 41: 211-217, 2000

Watson, ADJ, Adams, WM, Thomas, CB, "Craniomandibular osteopathy in dogs," Compendium Vet Med Small Animal (July): 911-922, 1995.